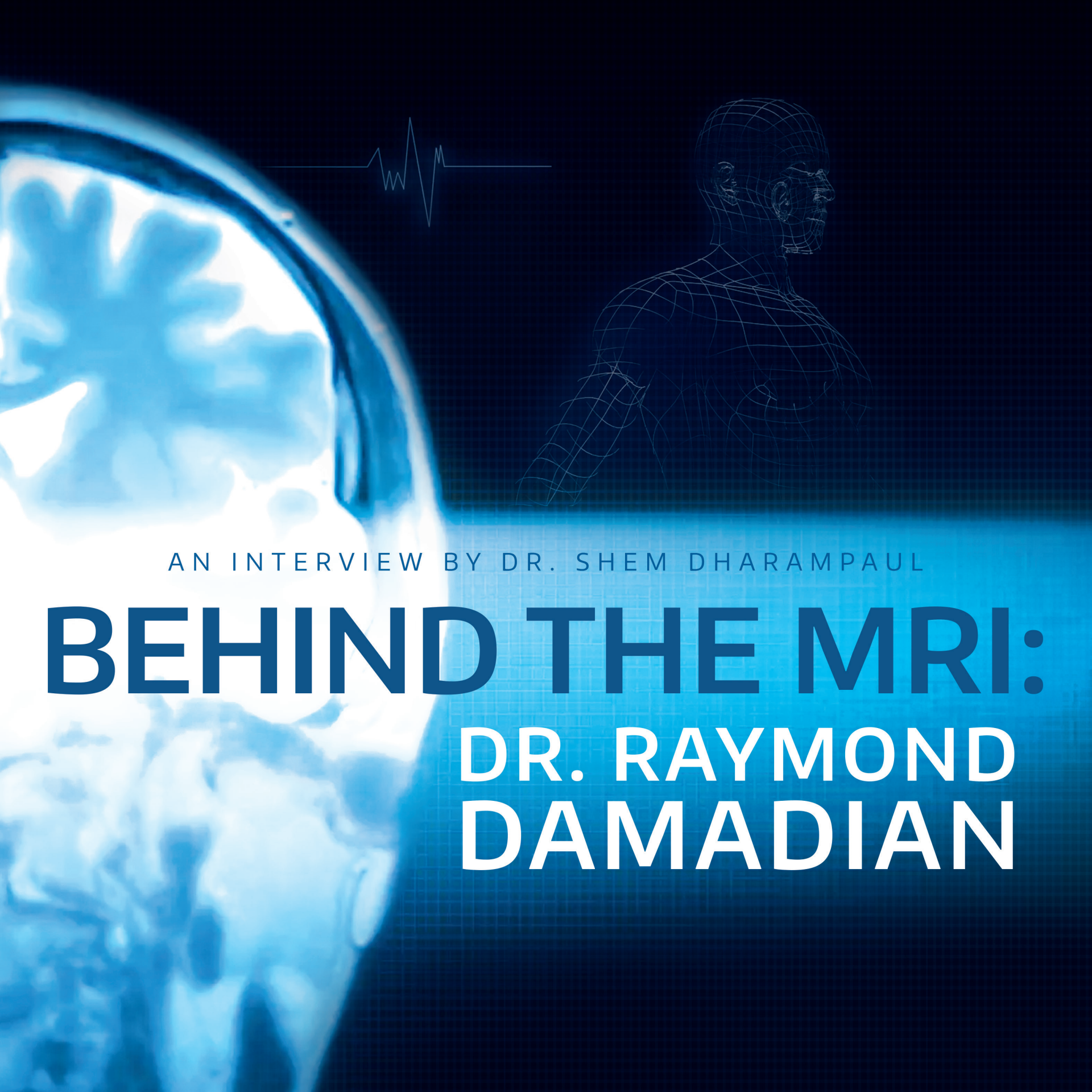


The background of the image is a dark blue grid. On the left, there is a large, bright blue MRI scan of a human brain. In the upper right, there is a white wireframe model of a human head and shoulders. A white ECG line is positioned above the wireframe figure.

AN INTERVIEW BY DR. SHEM DHARAMPAUL

BEHIND THE MRI:

DR. RAYMOND
DAMADIAN